The Skeleton



1. Skull
2. Clavicle
(collar bone)
3. Sternum
(breast bone)
4. Humerus
5. Ulna
6. Radius
7. Spine
(backbone)
8. Ribs
9. Pelvis
(hip bone)
10. Femur
11. Tibia
12. Fibula

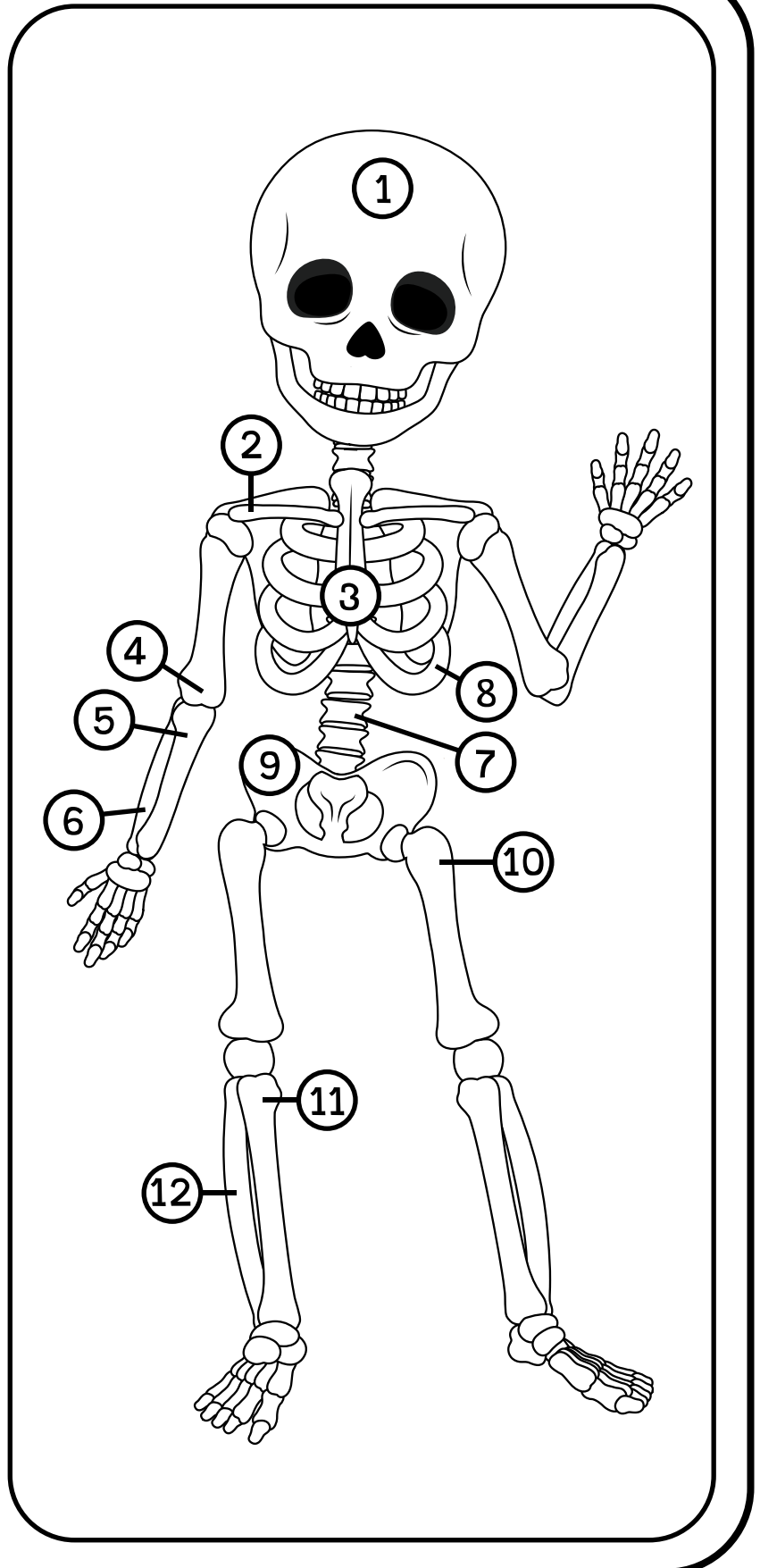

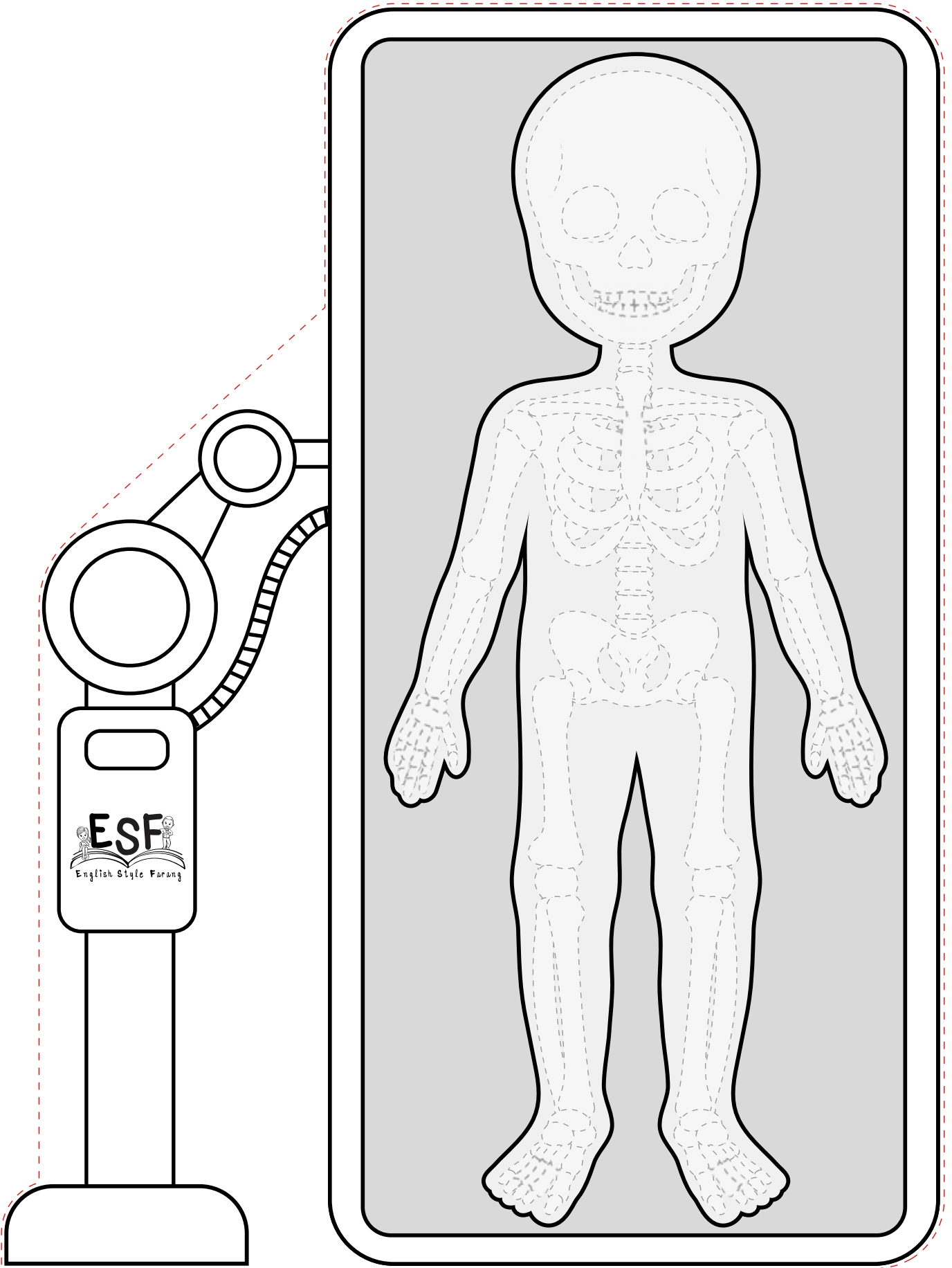

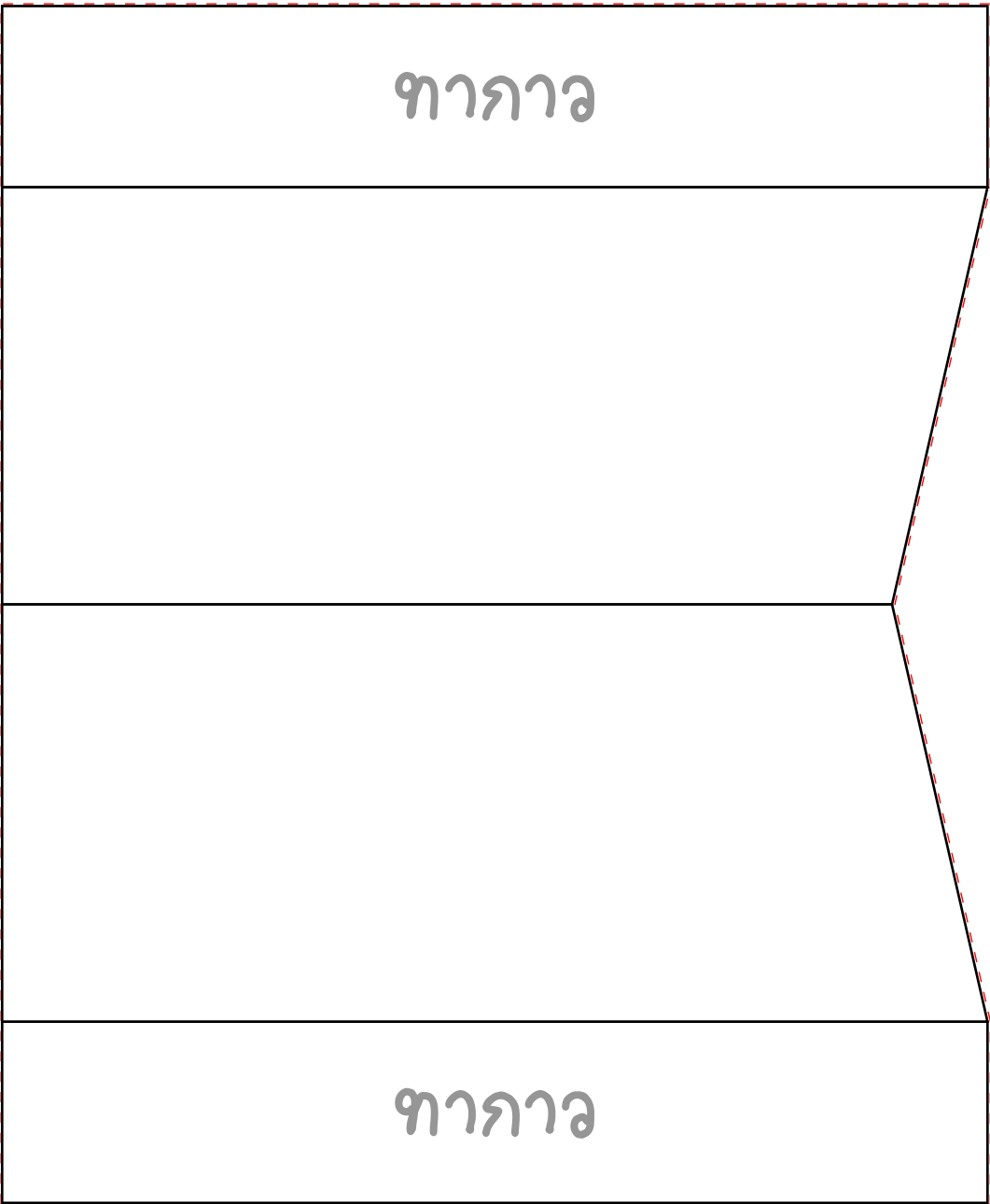

ทากาว

ทากาว



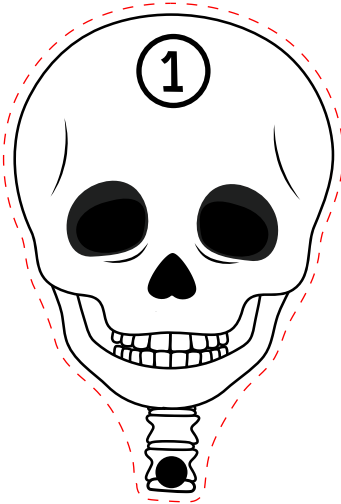

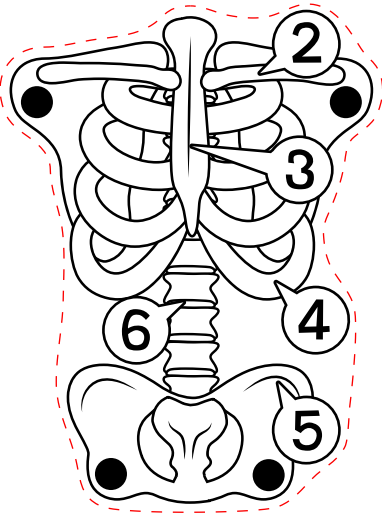

ฐานตั้ง

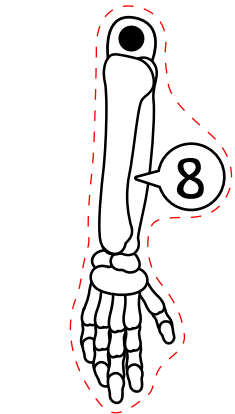

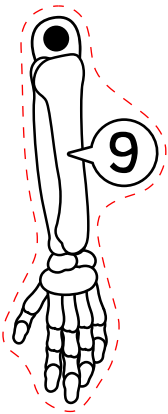

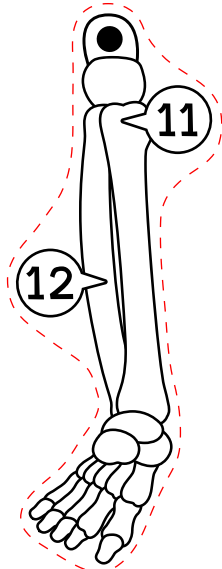

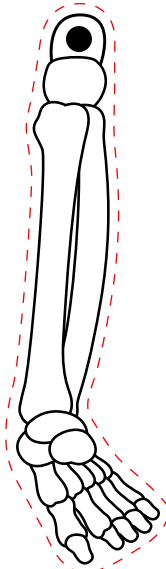

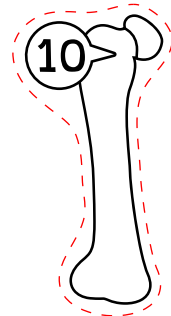

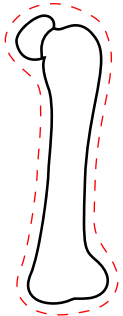

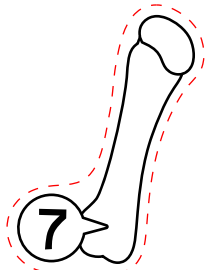

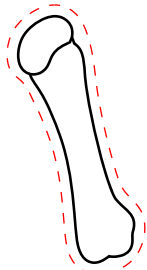

Glue x-ray cutout here

My Bones are:

1. _____
2. _____
3. _____
4. _____
5. _____
6. _____
7. _____
8. _____
9. _____
10. _____
11. _____
12. _____





ทากาว

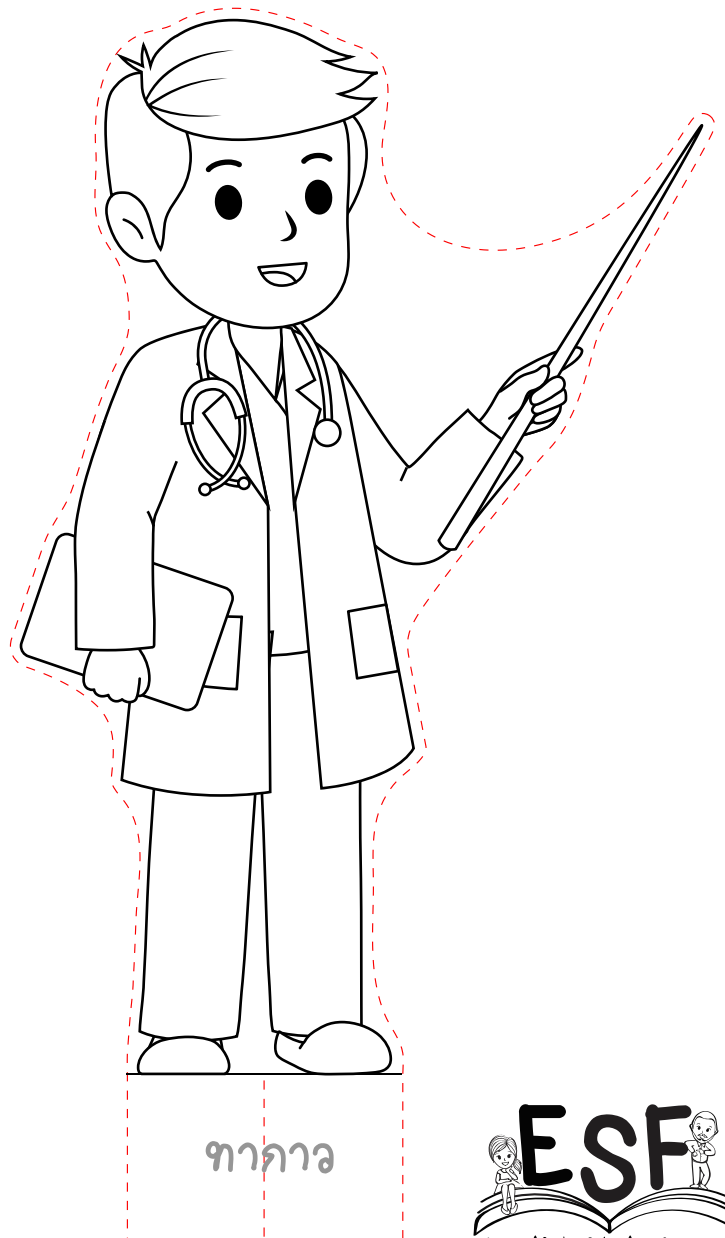

ทากาว

The Skeleton



1. Skull
2. Clavicle
(collar bone)
3. Sternum
(breast bone)
4. Humerus
5. Ulna
6. Radius
7. Spine
(backbone)
8. Ribs
9. Pelvis
(hip bone)
10. Femur
11. Tibia
12. Fibula







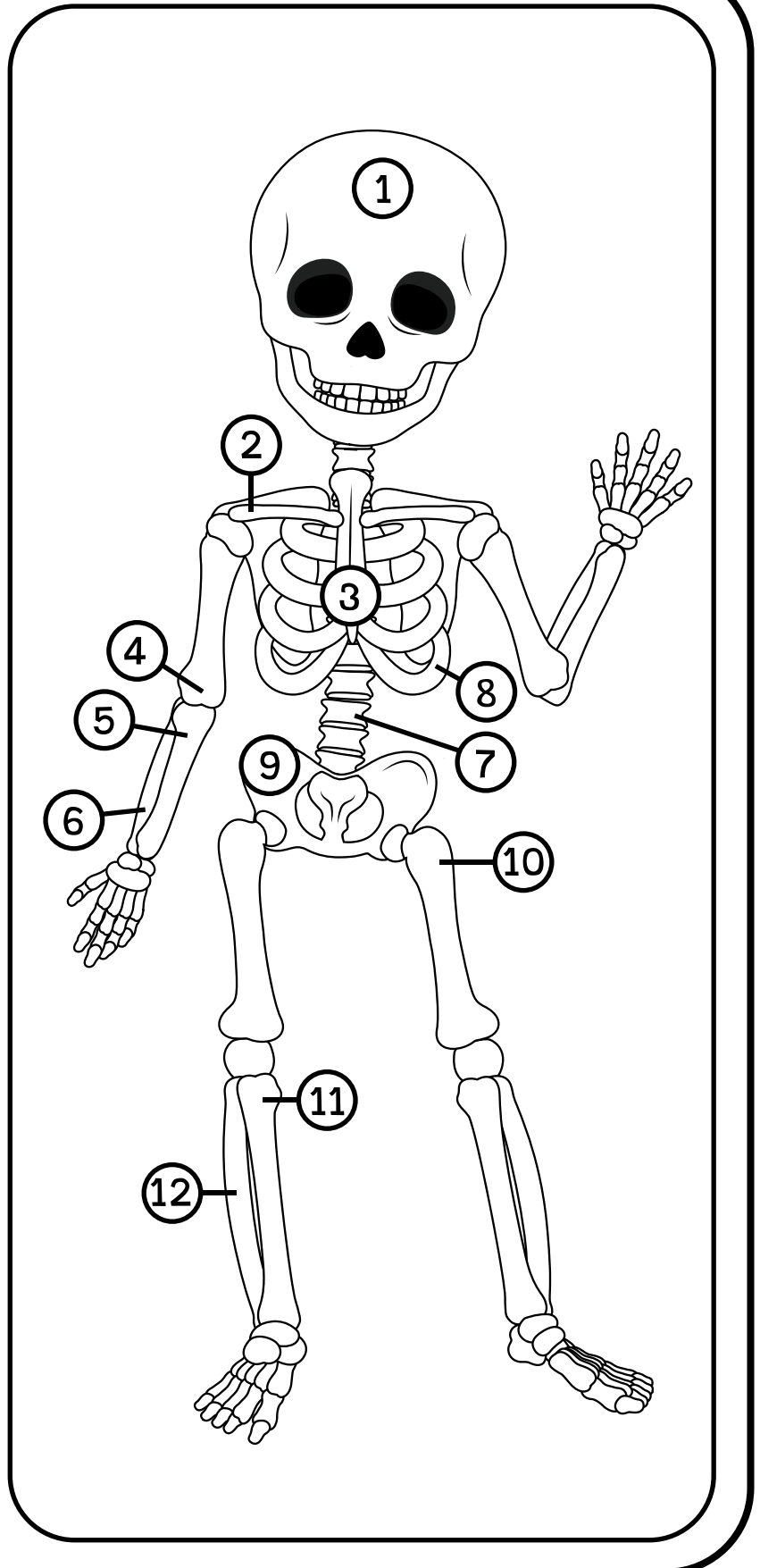

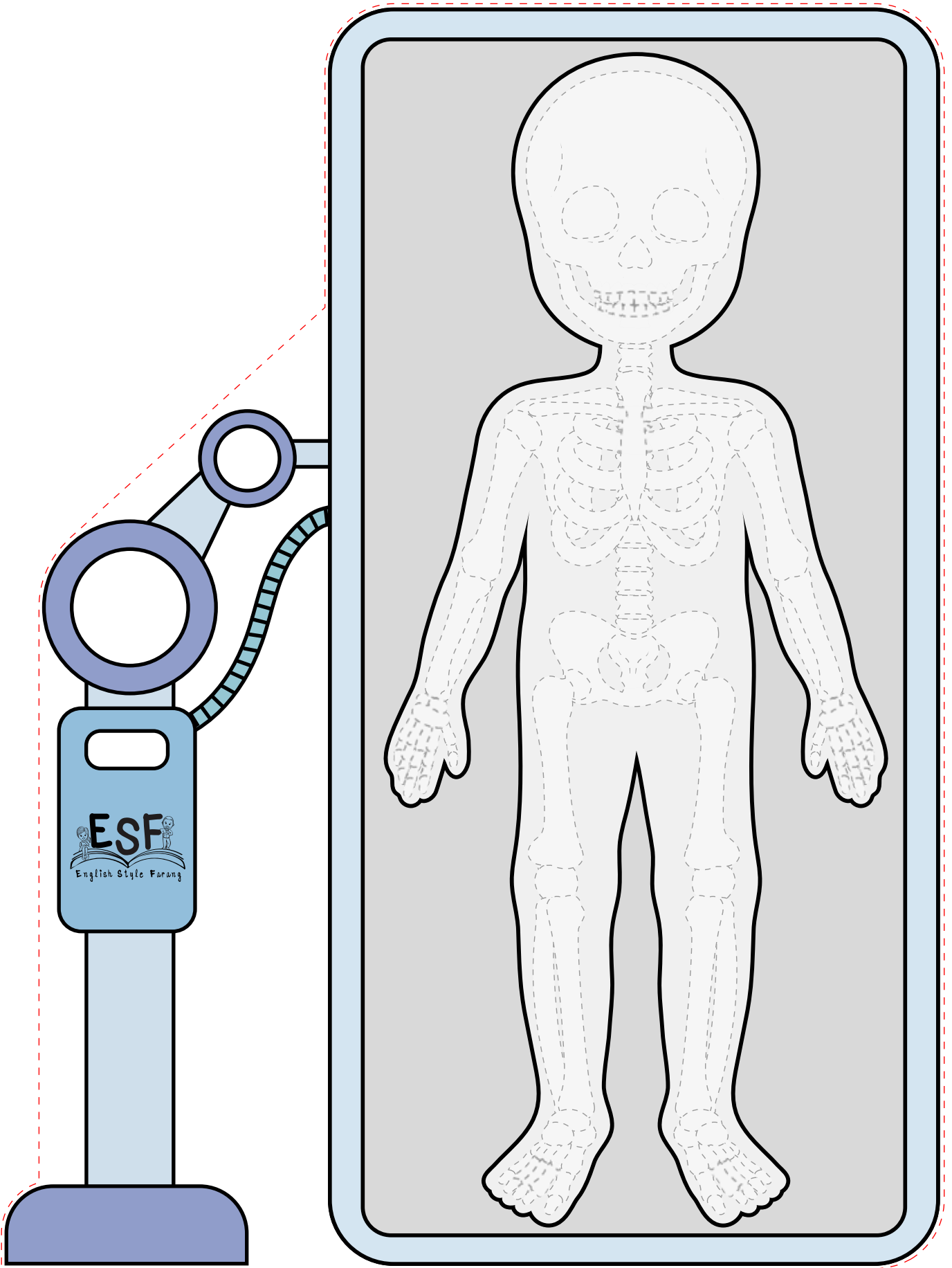

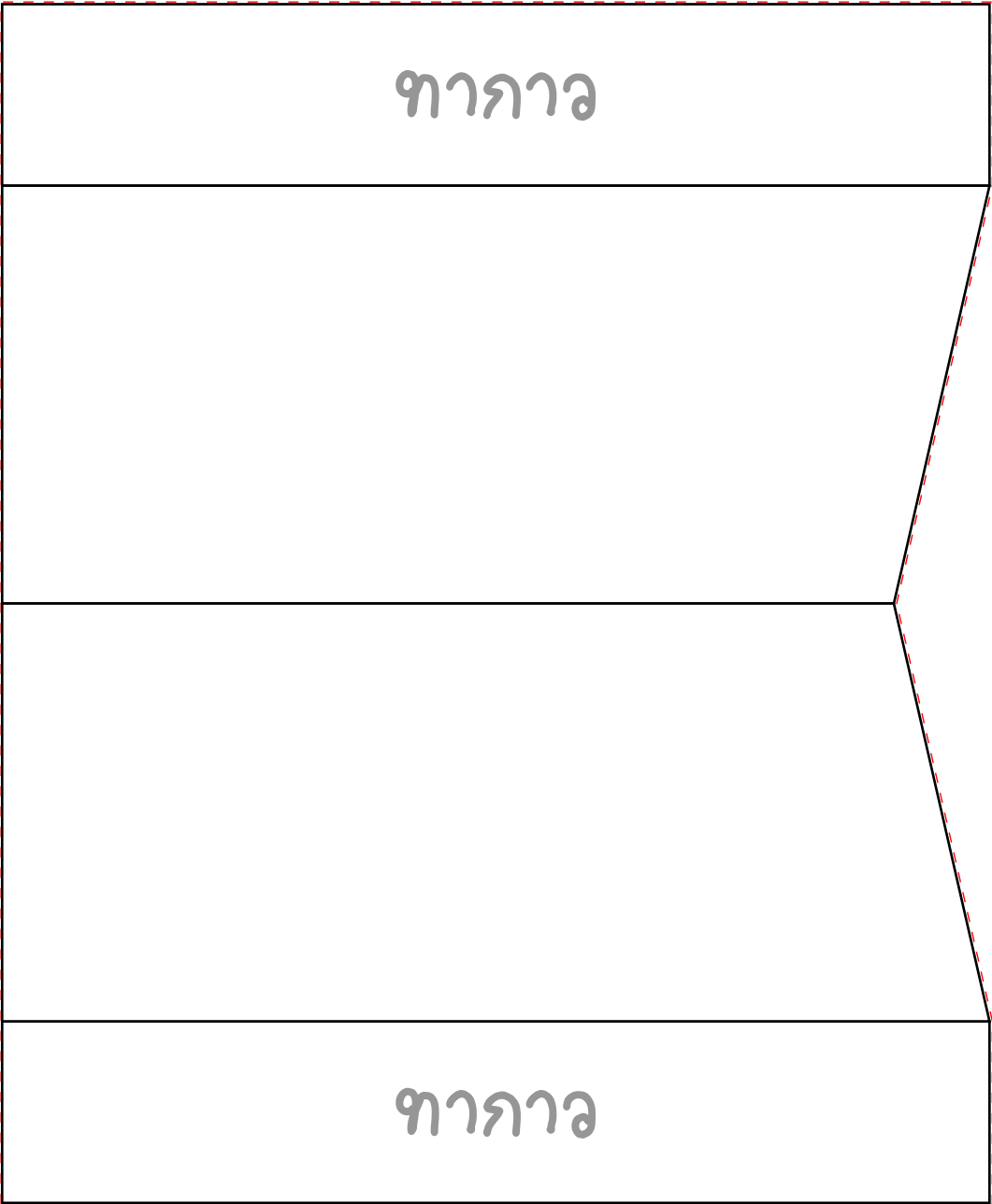

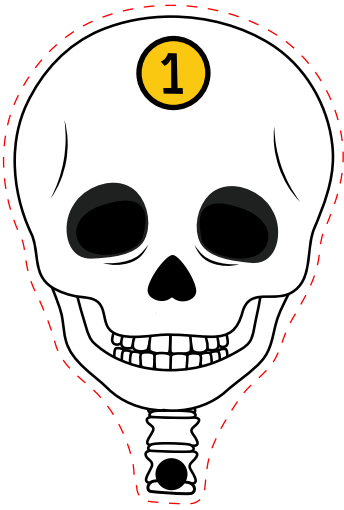

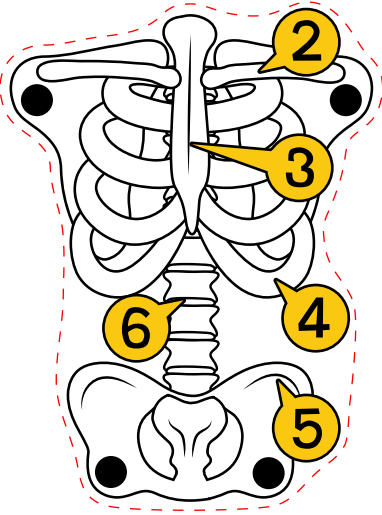

ฐานตั้ง

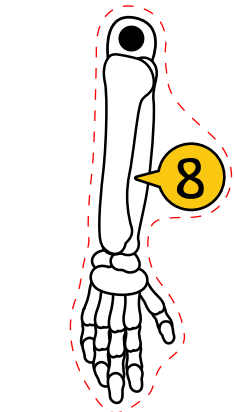

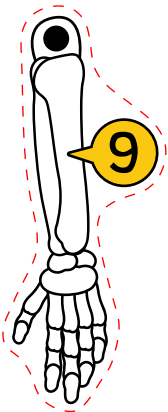

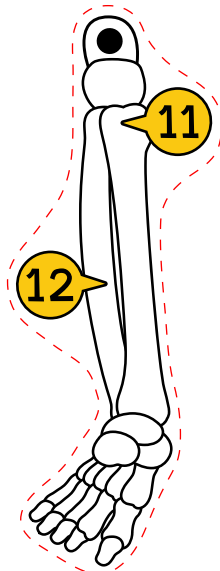

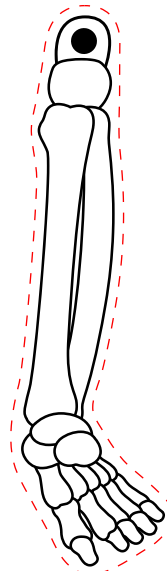

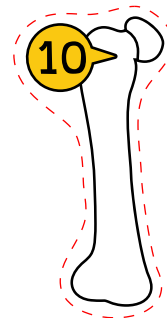

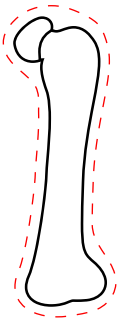

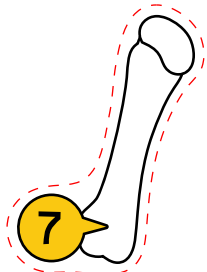

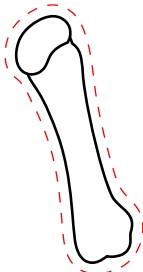

Glue x-ray cutout here

My Bones are:

1. _____
2. _____
3. _____
4. _____
5. _____
6. _____
7. _____
8. _____
9. _____
10. _____
11. _____
12. _____

ทากาว

ทากาว



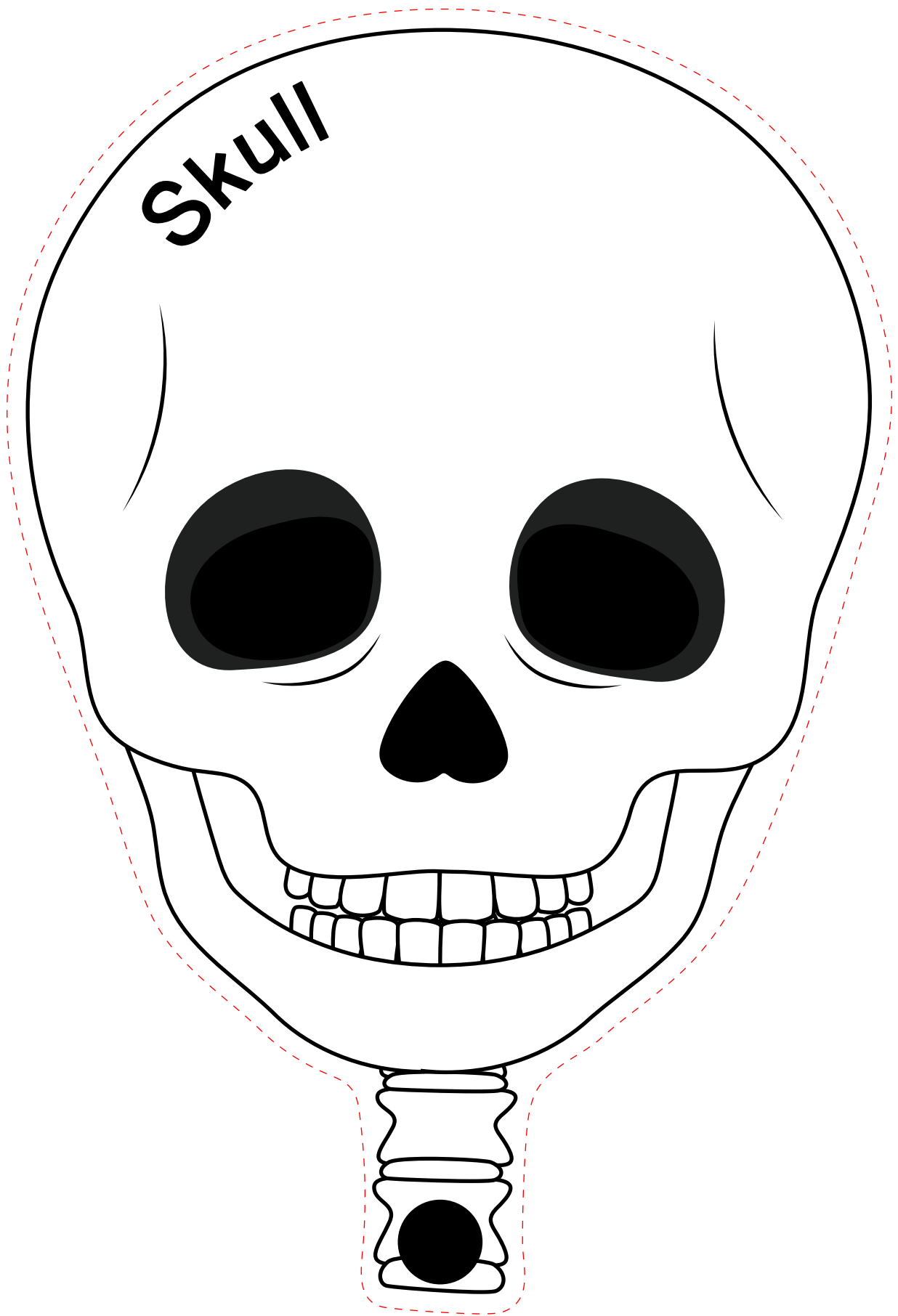

Skull







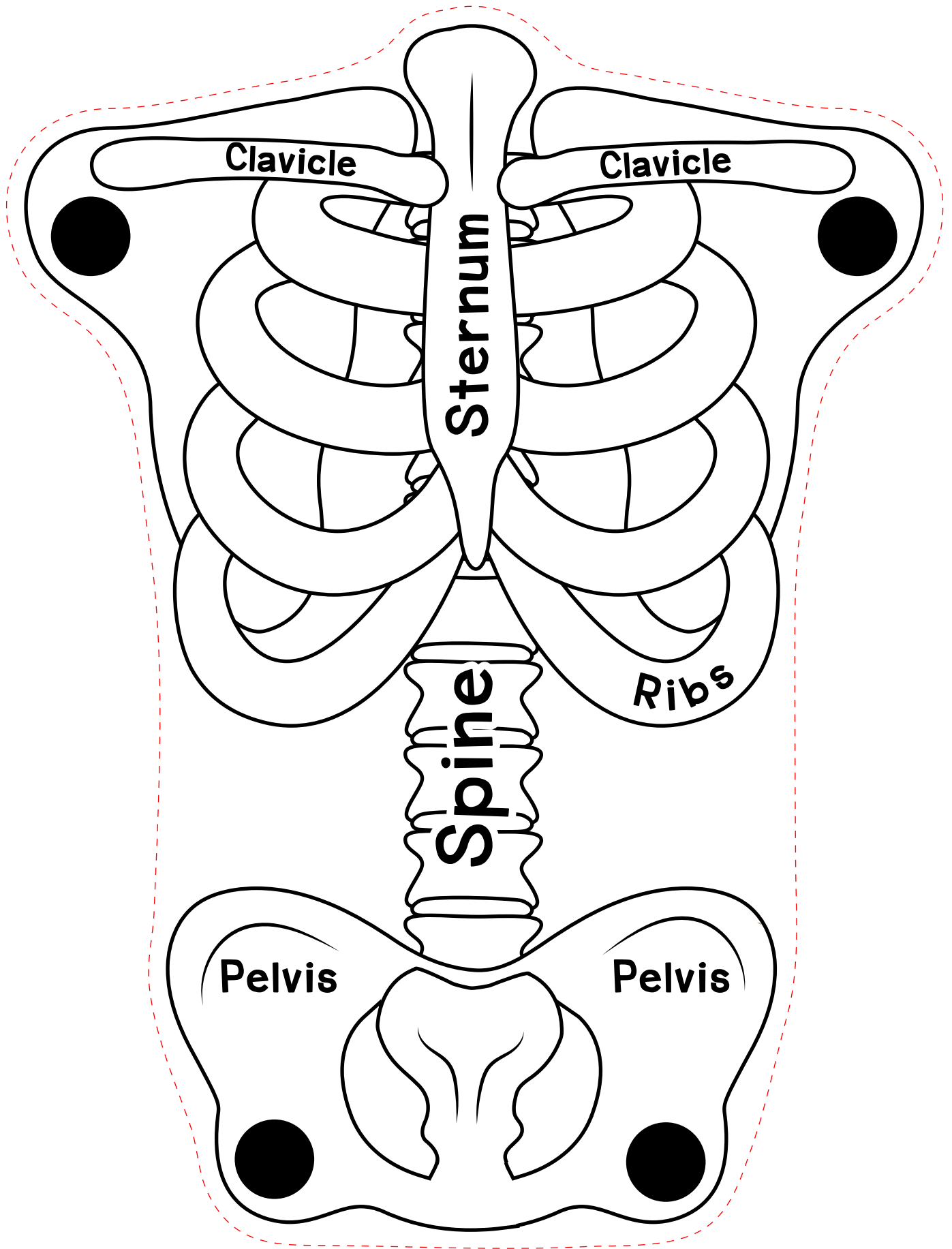

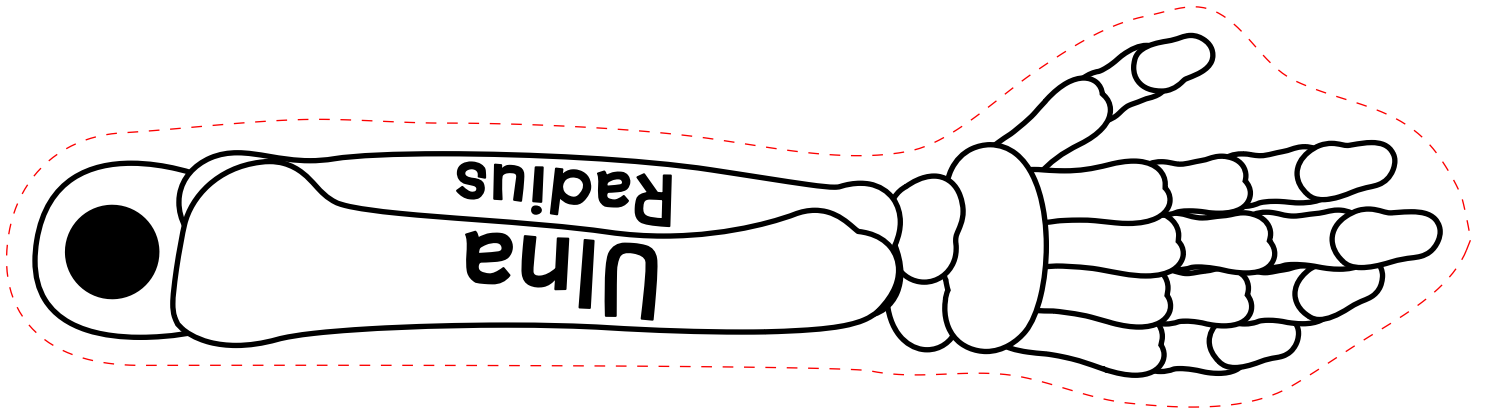

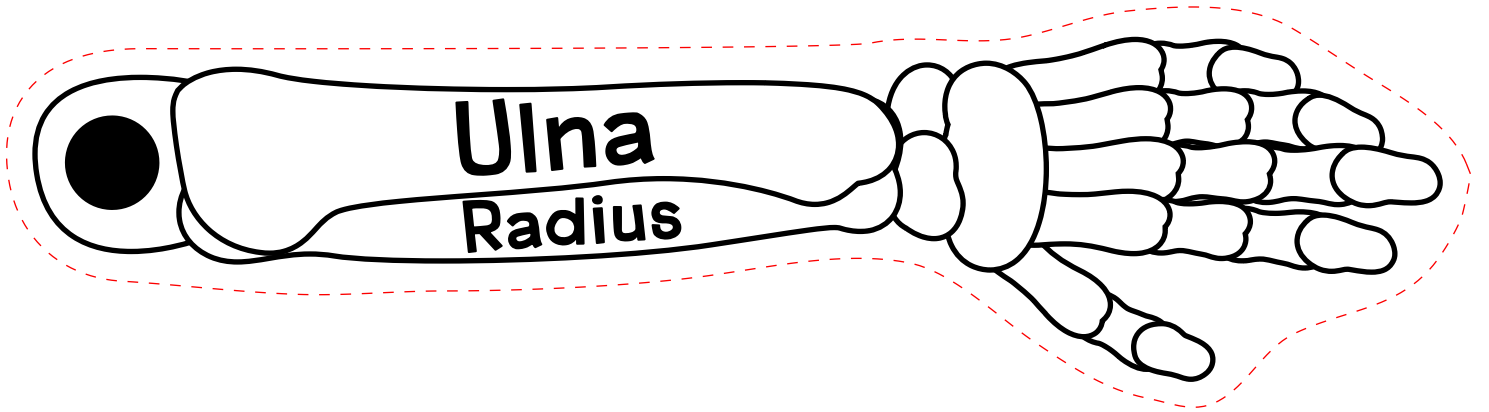

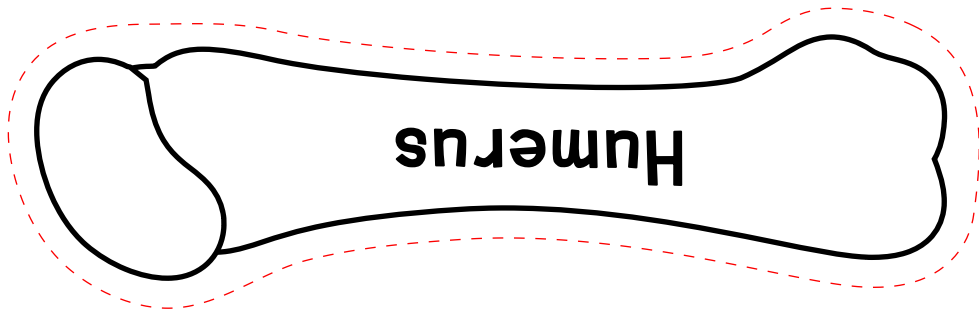

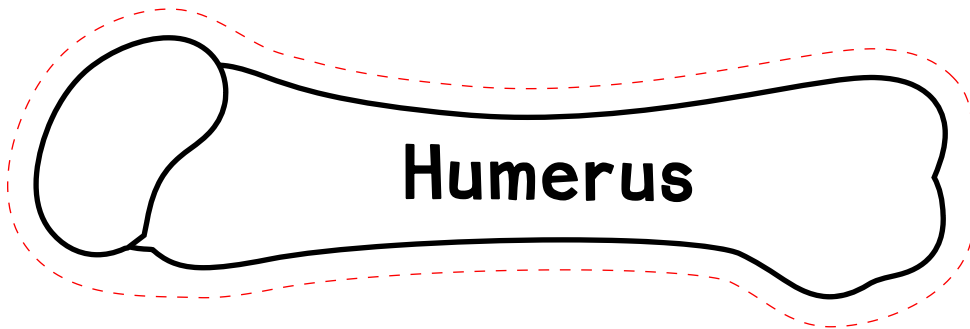

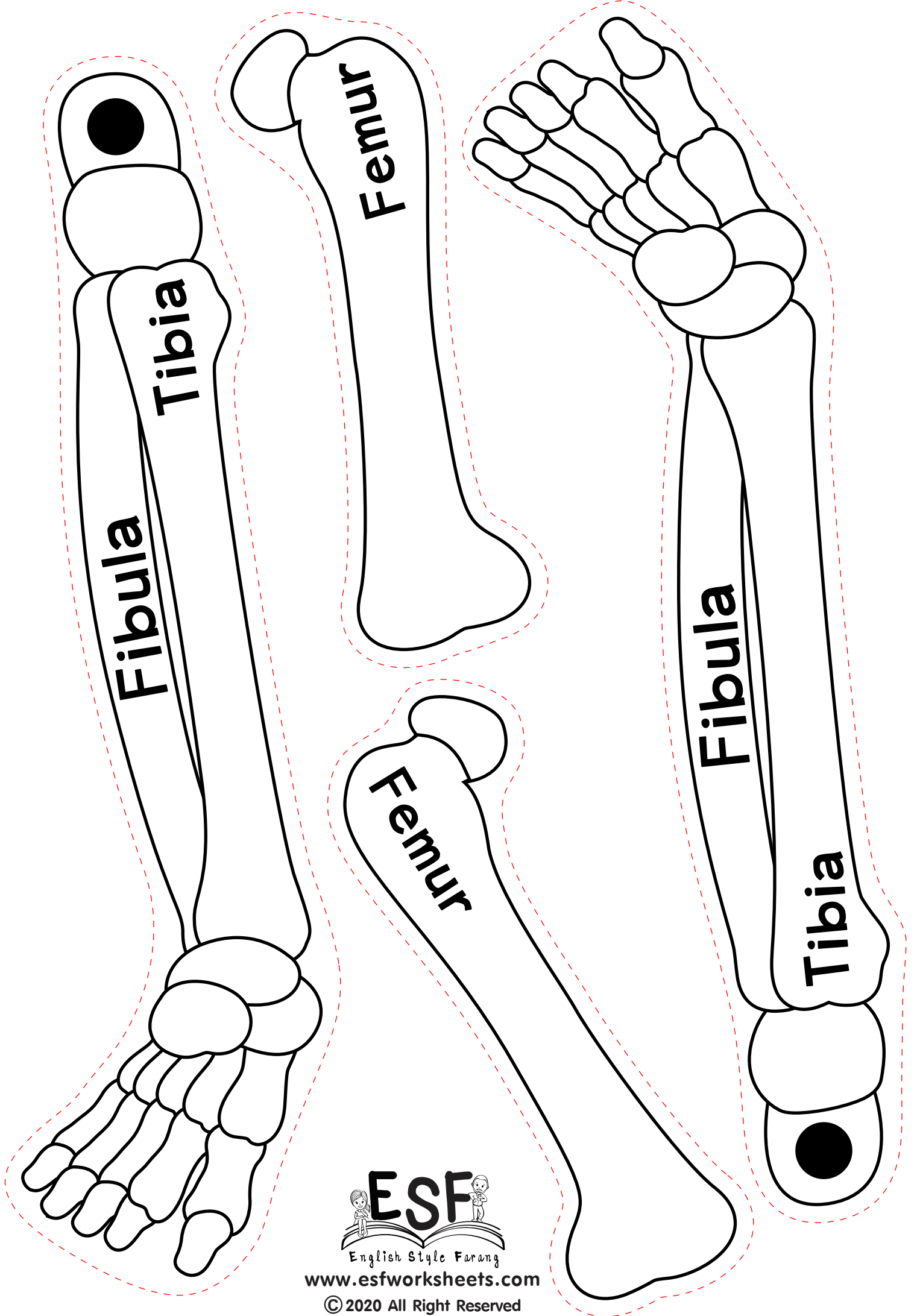

กิจกรรมลำดับที่สอง

ขั้นตอนที่ 1 : ตัดกระดาษ

ขั้นตอนที่ 2 : พับเหมือนรูปที่1.

ขั้นตอนที่ 3 : ทากาวตามแถบสีแดง
ตามรูปที่2

ขั้นตอนที่ 4 : ทากาวที่ฐานเครื่อง
X-ray และฐานที่ตั้ง
ของคุณหมอตตามรูปที่ 3

ขั้นตอนที่ 5 : เขียนชื่อของกระดูก
แต่ละส่วน



รูปที่ 1



รูปที่ 2



รูปที่ 3

เฉลย

- | | |
|---------------------------|------------|
| 1. Skull | 7. Humerus |
| 2. Clavicle (collar bone) | 8. Radius |
| 3. Sternum (breast bone) | 9. Ulna |
| 4. Ribs | 10. Femur |
| 5. Pelvis (hip bone) | 11. Tibia |
| 6. Spine (backbone) | 12. Fibula |



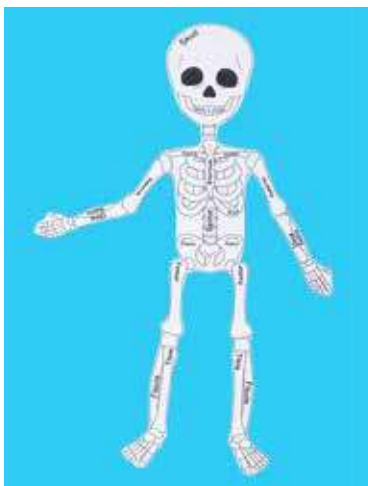

โครงกระดูกขนาดใหญ่